Article



Cross-sectional anatomic study of direct positional relationships between mandibular canal and roots of posterior teeth using cone beam computed tomography.

Sergey Lvovich Kabak,¹ Natallia Victorovna Zhuravleva,¹ Yuliya Michailovna Melnichenko¹ & Nina Alexandrovna Savrasova.²

Abstract: Objectives: To establish the frequency of the various types of direct contacts of the root apices with the wall of the mandibular canal and to determine gender differences in number of such contacts in a selected Belarusian population using cone beam computed tomography. Methodology: One hundred and two cone beam computed tomography scans were analyzed to classify the types of contact and three-dimensional relationship between the mandibular teeth and the mandibular canal. Results: The direct contact between the teeth and the mandibular canal was observed in 63.7% of patients. Overall 300 roots of 189 teeth were in direct contact with the mandibular canal: 9.3% were second premolars, 14.7% were first molars, 33.8% were second molars and 50.0% were third molars. There were no statistically significant differences in the number of teeth with direct contact of the root apices with the mandibular canal was most often found in the second and third molars. The root apices of the third molars had the greatest variability of location relatively to the mandibular canal.

Keywords: Cone-beam computed tomography; inferior alveolar nerve; mandibular canal; mandibular molars; mandibular premolars.

INTRODUCTION.

The mandibular canal (MC) starts with a foramen on the inner surface of the ramus of the mandible. Such terms as "inferior alveolar nerve canal" and "inferior dental canal" are often used in scientific publications.¹

First it runs downward obliquely, then forward almost horizontally and ends with the mental foramen near the roots of the premolars.² The canal contains the inferior alveolar nerve (IAN), which accompanies the artery and vein of the same name, as well as lymphatic vessels. There are two canals in the mandible. In some cases, there is direct positional relationship or direct communication between root apices of posterior teeth and the MC, where the closest distance is 0mm.^{3,4}

The proximity of the IAN to the roots of the lower molars and premolars is of great clinical relevance, particularly when performing invasive surgical procedures and during conventional root canal therapy.⁵

Inferior alveolar nerve damage may result from the endodontic treatment of mandibular molars and premolars and is a consequence of ISSN Online 0719-2479 - www.joralres.com © 2018

Affiliations: ¹Human Morphology Department, Belarusian State Medical University, Minsk, Belarus. ²Radiation Diagnosis and Radiation Therapy Department, Belarusian State Medical University, Minsk, Belarus.

Corresponding author: Yuliya Michailovna Melnichenko. Human Morphology Department, Belarusian State Medical University, Dzerzhinsky Avenue 83, Minsk, Belarus. Phone: (375291) 637867. E-mail: mjm1980@yandex.ru

 Receipt:
 05/14/2018
 Revised:
 08/29/2018

 Acceptance:
 10/01/2018
 Online:
 11/19/2018

Conflict of interests: The author declare no conflict of interests.

Ethics approval: The present study was approved by the Medical Ethics Committee of the Belarusian State Medical University, Minsk, Belarus (Protocol No.: 2017/2).

Funding: The study had no sponsorship.

Authors' contributions: This work was carried out in collaboration between all authors. All authors read and approved the final manuscript.

Acknowledgements: None.

Cite as: Kabak SL, Zhuravleva NV, Melnichenko YN & Savrasova NA. Cross-sectional anatomic study of direct positional relationships between mandibular canal and roots of posterior teeth using cone beam computed tomography. J Oral Res 2018;7(8):356-362. doi:10.17126/joralres.2018.079 Cross-sectional anatomic study of direct positional relationships between mandibular canal and roots of posterior teeth using cone beam computed tomography. J Oral Res 2018;7(8):356-362. doi:10.17126/joralres.2018.079

the chemical, mechanical or thermal irritation.⁶

A neurotoxic effect could be potentially caused by sodium hypochlorite, used for chemical disinfection of root canals, or paraformaldehyde-containing obturation materials.⁷ An endodontic instrument advancing beyond the apical foramen or an inflammatory infiltrate forming around the apex of the root are possible mechanical irritants that can damage the inferior alveolar nerve.⁸ The nerve can also be affected by high temperatures when the thermoplasticized gutta-percha obturation techniques are violated.⁹

The inferior alveolar nerve damage is accompanied by neurological symptoms such as labiomandibular paresthesia or complete anesthesia of the lower lip.⁷ The symptoms may appear at any stage of endodontic treatment (during instrumentation/irrigation or obturation of the canal).

In most cases, the location of the mandibular canal is assessed in vivo on conventional periapical or panoramic radiographs. However, 2D radiographs have a number of disadvantages, such as the lack of buccallingual information, interference by the buccal plate, and the inherent magnification and distortion. The real relationship between the mandibular canal and the surrounding anatomical structures can be obtained using cone beam computed tomography (CBCT).¹⁰

The aim of the present cross-sectional study is to establish the frequency of the various types of direct contacts of the root apices with the wall of the mandibular canal, and to determine gender differences in the number of such contacts in a selected Belarusian population using cone beam computed tomography.

MATERIALS AND METHODS.

The present study was approved by the Ethics Committee of the Belarusian State Medical University (record of meeting 03.10.2017 No.2). Signed informed consents were obtained for the patients both for the treatment and for using their data for research purposes.

One hundred and two cone beam computed tomography (CBCT) scans were analyzed from 2014 to 2017 at the Minsk hospitals dental outpatient clinics. Images were performed for different clinical reasons such as dental implant planning, diagnosis of radiolucent lesions and temporomandibular joint disorders. The CBCT scans were selected according to the following inclusion criteria: the complete visualization of the mandibular canal, and presence of the second premolars, and first and second molars on both sides. The exclusion criteria were defined as any history of orthognathic surgery and/or mandibular orthodontic treatments, previous mandibular fractures, dental disorders, severe mandibular growth retardation or any other pathology. According to our inclusion and exclusion criteria, the final sample group included data from 102 patients (56 males and 46 females). The mean age of the patients was 30.3 years old (SD±10.7) (ranged from 16 to 66 years).

CBCT images were obtained by the Galileos GAX5 scanner using standard settings (85 kV; tube current 5-7mA; acquisition period 14s; effective radiation time 2-6s; voxel size 0.3*0.3*0.3mm). Axial, sagittal, panoramic and formatted transverse tomograms were assessed using GALILEOS Viewer (Sirona, Bensheim, Germany).

The location of the mandibular canal in relation to the roots of the mandibular second premolars and molars was defined as following:¹¹

Class I: the mandibular canal is located apically from the tooth root/roots (apical position) (Figure 1. A, B, C);

Class II: the mandibular canal is located on the buccal side of the tooth root/roots (buccal position) (Figure 1. D, E);

Class III: the mandibular canal is located on the lingual side of the tooth root/roots (lingual position) (Figure 1. F, G, H);

Class IV: the mandibular canal is located between the roots of teeth (interradicular position) (Figure 1. I).

Contacts of the roots and the mandibular canal in each class (the distance between root and MC=0mm) were divided into three types:¹¹

Type 1 - the roots are in contact with the mandibular canal wall with a complete radiopaque (white) line (Figure 1. B)

Type 2 - the roots are in contact with the mandibular canal wall with a defective white line (Figure 1. F G)

Type 3 - the roots of the mandibular second premolar and molars penetrate the mandibular canal (Figure 1. E, H)

The images were analyzed by two researchers to classify the type of the contact and three-dimensional relationship between the mandibular teeth and the mandibular canal. In case of disagreement, a senior professor took part in the test with Yates's correction and Fisher's exact test were discussion and a consensus decision was recorded.

The software package «Statistica 10.0» was used for the statistical analysis of the obtained data. The chi square

used to compare observed groups. Results were considered statistically significant when the probability of faultless prognosis was calculated at 95.5% (p<0.05).

Number of teeth in direct contact	Patients	Male	Female
with MC simultaneously			
2	13	9	4
3	8	2	6
4	20	11	9
5	2	2	-
6	4	1	3
8	1	1	-
Total	48	26	22

Table 1. Number of patients with multiple direct contacts of teeth with the mandibular.

Table 2. Direct contact of the teeth with the mandibular canal.

				Dire			
Gender	Tooth	Number	Number	Number	Number	Frequency	<i>p</i> -value
		of patients	of teeth	of patients	of teeth	(%)	
Male	2 nd premolar	56	112	7	10	8.9	0.97 ^{ns}
Female		46	92	7	9	9.8	
Male	1 st molar	56	112	10	18	16.1	0.45 ^{ns}
Female		46	92	8	12	13	
Male	2 nd molar	56	112	23	37	33	0.6 ^{ns}
Female		46	92	20	32	34.8	
Male	3 rd molar	42	78	23	35	44.9	0.17 ^{ns}
Female		35	64	24	36	56.3	
Total	2 nd premolar	102	204	14	19	9.3	
	1 st molar	102	204	18	30	14.7	
	2 nd molar	102	204	43	69	33.8	
	3 rd molar	77	142	47	71	50	

Comparison between male and female was assessed using chi-test – Pearson's chi-squared test with Yates's correction or Fisher's exact test. ns= Not significant.

Table 3. Bilateral direct contact of the teeth with the mandibular canal.

Tooth		h in direct conta he left and right			Tooth in direct contact with MC only on one side							
	Total ⁺	Mesial roots [‡]	Distal roots§	Total	Right	Left						
2 nd premolar	5			9	4	5						
1 st molar	12	6	7	6	2	4						
2 nd molar	26	19	20	17	13	4						
3 rd molar	24	20	22	23	13	10						
Total	67	45	49	55	32	23						

t: Number of teeth having mesial and/or distal roots in direct contact with MC.

‡: Mesial roots were in direct contact with MC on the left and right side simultaneously.

§: Distal roots were in direct contact with MC on the left and right side simultaneously.

Kabak SL, Zhuravleva NV, Melnichenko YN & Savrasova NA.

Cross-sectional anatomic study of direct positional relationships between mandibular canal and roots of posterior teeth using cone beam computed tomography. J Oral Res 2018;7(8):356-362. doi:10.17126/joralres.2018.079

Table 4. Position of the mandibular canal in relation to the roots and type of the contact.

Roots	No Direct contact	Direct contact										_												
		Premolar	Fi	rst m	olar	(M1)			Sec	cond	d ma	olar	(M2)			Thi	rd m	nolai	r (M	3)			Ν
	P M1 M2 M3 N	Type Type Type N	Ту	rpe l	Тур	se II	Тур	e III	Ν	Тур	be l	Тур	e II	Туре		Ν	Тур	el	Тур	e II	Ty	pe III	Ν	
			m	d	m	d	m	d		m	d	m	d	m	d		m	d	m	d	m	d		
Class I†	170 286 150 40 646	19 19	9 16	5 20	3	1			40	36	41			1		77	17	18	6	5	9	9	64	200
Class II‡	8 19 133 109 269		-	1					1	11	16				1	28	15	16	4	4		1	40	69
Class III§	7 61 14 2 84			1				1	1			11	17	3	2	5	3	5	4	4	1	3	20	69
Class IV¶														1		1			1	1	2		4	5
Total	185 366 297 151 999	19 19	9 16	5 22	3	1			42	36	41	11	17	3	2	111	35	39	15	14	12	13	128	300

†: The mandibular canal is located apically. **‡**: The mandibular canal is located on the buccal side. **§**: The mandibular canal is located on the lingual side. **¶**: The mandibular canal is located between the roots. **Type I**: Contact with a complete white line. **Type II**: Contact with a defective white line. **Type III**: Penetration of the mandibular canal.

Figure 1. Relation of root apices to the mandibular canal.

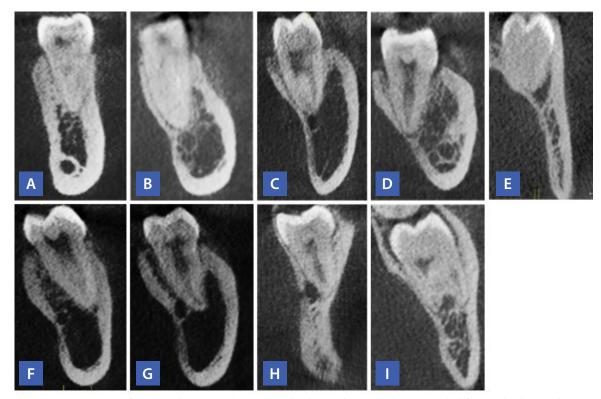

A: Class I: Apical position, no contact. B: Class I: Apical position with complete white line. C-Class I: Apical position with defective white line. D-Class II: Buccal position, no contact. E-Class II: Buccal position with penetration of the mandibular canal. F-Class III: Lingual position, no contact. G-Class III: Lingual position with penetration of the mandibular canal. I-Class IV: Interradicular position with penetration of the mandibular canal. I-Class IV: Interradicular position with penetration of the mandibular canal.

RESULTS.

On the 102 CBCT scans examined 754 second premolars, second and third molars were observed, for a total of 1299 roots.

In this sample, the direct contact of 300 roots of 189 teeth with the mandibular canal wall was detected on 65 CBCT scans (63.7% of the scans examined), including 31 in women and 34 in men. In 17% of samples, only one tooth was observed, having at least one root in direct

contact with the mandibular canal. Data on the number of patients with multiple direct contacts of teeth with the mandibular canal(s) is presented in Table 1.

Analyzing the number of teeth with roots in direct contact with the mandibular canal on one side only, we found that in 46 cases there was one tooth; in 49 cases there were two teeth with roots in contact with the same canal; in 11 cases there were three teeth, and in three cases there were four teeth in that type of the relationship. In 30.9% of cases two to four teeth had roots in direct contact with the same mandibular canal simultaneously.

Nineteen second premolars (9.3% of the total number of premolars), 30 first molars (14.7% of the total number of the first molars), 69 second molars (33.8% of the second molars) and 71 third molars (50% of the third molars) were in direct contact with the mandibular canal. There were no statistically significant differences between the number of teeth in direct contact with MC in males and females. (Table 2)

The frequency of the symmetrical direct contact with the mandibular canal was assessed in the contralateral teeth in which at least one had a direct contact with the canal. In 67 cases (54.9%) the direct contact of one or both of the roots of the teeth with the wall of the mandibular canal was detected simultaneously on the right and left sides of the mandible, in 32 cases (26.2%) – only on the right side, and in 23 cases (18.9%) – on the left side only. (Table 3)

Most often the roots of the second and third molars were in direct contact with the wall of the mandibular canal. There were 112 mesial and 126 distal roots observed in total. (Table 4) In more than half of cases, the apices of the roots of M3 and M2 were in direct contact with the mandibular canal wall. In those cases, the integrity of the cortical plate was usually maintained in the area of the contact. (Type 1) However, some cases of the mandibular canal wall penetration by roots (Type 3) were detected. That type of the interaction was found in the mesial root of one second molar, 12 mesial and 13 distal roots of the third molars.

It was found that 29.7% of the roots of the second molars and 46.9% of the roots of the third molars interacted with the wall of the mandibular canal on the lateral surface of the root .(Class II & III) Of the 41 roots of the second and third molars located on the lingual side of the mandibular canal (Class III), 25 roots (61%) were in direct contact with the mandibular canal. Of the 310 roots of M2 and M3 located on the buccal side of the mandibular canal (Class II), 68 roots (22%) were in direct contact with it. Isolated cases of canal location between the roots of the teeth and the presence of the contact between them were noted. (Class IV) Those cases were observed in three roots in second and third mandibular molars. The mandibular canal was located between the mesio-buccal and mesio-lingual roots.

DISCUSSION.

The direct contact of the roots with the mandibular canal is an unfavorable variation of the anatomical structure because of the possible iatrogenic injury of the inferior alveolar nerve during endodontic treatment due to the direct interventions related to the treatment or the application of an instrument beyond the apical foramen. The inferior alveolar nerve may be injured during extraction of the mandibular third molar, which often results in severe complications for patients. In the Lee *et al.*,¹² study the mean incidence of nerve damage during extraction of the mandibular third molar was 0.65%. In the group of patient who exhibited an overlap between the mandibular third molar and MC on panoramic radiograph the incidence of nerve damage was 1.1%.

According to published data, the roots of the third molars have the closest location to the mandibular canal. Shneider *et al.*,¹³ found the direct contact with the MC in 46.7% of third molars. In samples analyzed by Bürklein *et al.*,³ and Aksoy *et al.*,⁵ such contacts were detected in 31.3% and 32.2% of cases respectively. We found a direct contact of the roots with the mandibular canal in 50% of the third molars.

According to Kovisto et al.,14 who did not include the third molars, the roots of the second molars were the closest to the mandibular canal. Nair et al.,15 found that the roots of the second molars were in direct contact with the inferior alveolar canal in 20.4% of the cases on the right side and 13.6% of the cases on the left side in sample of 44 patients. According to our data, the roots of 69 second molars (33.8% of the total number of the second molars) in 43 cases (20 women and 23 men) were radiographically in direct contact with the MC. The incidence was twice as high as the data given by Bürklein et al.,3 and Aksoy et al.,⁵ which showed the direct contact of roots with the canal in 15.2% and 16% of the second molars respectively. They considered that their investigation was the first study reporting the relatively high incidence of the direct contact between the root apices with the mandibular canal.

The most frequently endodontically treated tooth is the first mandibular molar¹⁶ and the proximity of the inferior

alveolar nerve to root structures is a critical anatomic issue for this surgery, even with the advanced technology available. 17

We found the roots of 30 first molars to be in direct contact with the wall of the mandibular canal (14.7% of total number of molars) in 18 cases, including 8 women and 10 men. Nineteen mesial and 23 distal roots were in direct contact with the canal. Bürklein *et al.*,³ found a similar relationhip in 2.9% of teeth. In the cohort surveyed by Simonton *et al.*,¹⁷ IAN immediate contact with one or two roots of the first mandibular molars was present in 3% of patients. Three persons had only the distal root in contact with the nerve, and one person only the mesial root. In two cases, both roots of the first molar interacted with the nerve.

According to our data, the roots of 9.3% of the second premolars were in direct contact with the upper wall of the mandibular canal. Direct communication between second premolar and the MC was found in 3.2% of teeth by Bürklein *et al.*,³ and in 3.3% of teeth by Aksoy *et al.*⁵

Individual variations in the position of the mandibular canal relatively to the roots were assessed in the present study. The canal can be located below the roots, on the buccal or lingual side. The roots of the third molars have the greatest variability regarding their location relatively to the MC. According to our data, the frequency of direct contact between the teeth and the mandibular canal wall increases insignificantly when it is located lingually.

The previous study¹⁸ demonstrated that there is an increasing potential for an IAN injury when the mandibular canal is situated lingually. Gu *et al.*,¹¹ hypothesize that the lingually positioned MC is more likely to be in contact with the mandibular third molar due to insufficient space, as well as a interradicular position of the mandibular canal. In contrast, as stated by Xu *et al.*,¹⁹ the highest rates of IAN injury occur when the roots of impacted third molars are located buccally in relation to the MC.

It is known that the distance between the root apices of

the posterior teeth (except the third molars) and the wall of the mandibular canal depends on the age and gender of the patients^{10,14} and It increases with age. In women of all age groups, the distance between the root apices of the second molars and mandibular canal is significantly less than in men of the same age group.⁹ That difference can explain why chronic pain after endodontic treatment occurs four times more often in women than in men.²⁰ No statistically significant gender difference in the number of molars having direct contact with MC was observed in the present study.

The high frequency of the direct contact of roots with the mandibular canal, as well as the high incidence of bilateral symmetry of such relations, are most likely related to the fact that the individual anatomical features of the mandible are more determined by genetic than by environmental factors. The ethnic differences between the assessed populations can explain the significant discrepancies in the incidence of the direct contact relationship between the posterior teeth and the mandibular canal obtained in the present study compared to the published data.

CONCLUSION.

Cone beam computed tomography indicated a relatively high population frequency of the direct contact between the apex or lateral surface of the roots of the posterior teeth and the mandibular canal. The direct contact of the root apices with the mandibular canal was most often found in the symmetrically located second and third molars. The root apices of the third molars had the greatest variability of location relatively to the mandibular canal. An accurate knowledge of the topographic-anatomical relationships between the roots of the teeth and the mandibular canal in a particular patient reduces the probability of iatrogenic inferior alveolar nerve lesions upon removal, endodontic treatment, or apical resection of the apex of the root of the posterior teeth of the mandible.

REFERENCES.

1. von Arx T, Lozanoff S. Clinical Oral Anatomy. 1st Ed. Switzerland: Springer International Publishing; 2017.

3. Bürklein S, Grund C, Schäfer E. Relationship between Root

Apices and the Mandibular Canal: A Cone-beam Computed Tomographic Analysis in a German Population. J Endod. 2015;41(10):1696–700.

4. Zahedi S, Mostafavi M, Lotfirikan N. Anatomic Study of Mandibular Posterior Teeth Using Cone-beam Computed

^{2.} Singh V. Textbook of Anatomy Head, Neck, and Brain Volume III. 2nd Ed. India: Elsevier; 2014.

Tomography for Endodontic Surgery. J Endod. 2018;44(5):738–43. 5. Aksoy U, Aksoy S, Orhan K. A cone-beam computed tomography study of the anatomical relationships between mandibular teeth and the mandibular canal, with a review of the current literature. Microsc Res Tech. 2018;81(3):308–14.

6. Hiremath H, Agarwal R, Hiremath V, Phulambrikar T. Evaluation of proximity of mandibular molars and second premolar to inferior alveolar nerve canal among central Indians: A conebeam computed tomographic retrospective study. Indian J Dent Res. 2016;27(3):312–6.

7. Alves FR, Coutinho MS, Gonçalves LS. Endodonticrelated facial paresthesia: systematic review. J Can Dent Assoc. 2014;80:e13.

8. Chong BS, Quinn A, Pawar RR, Makdissi J, Sidhu SK. The anatomical relationship between the roots of mandibular second molars and the inferior alveolar nerve. Int Endod J. 2015;48(6):549–55.

9. Scolozzi P, Lombardi T, Jaques B. Successful inferior alveolar nerve decompression for dysesthesia following endodontic treatment: report of 4 cases treated by mandibular sagittal osteotomy. Oral Surg Oral Med Oral Pathol Oral Radiol Endod. 2004;97(5):625–31.

10. Kawashima Y, Sakai O, Shosho D, Kaneda T, Gohel A. Proximity of the Mandibular Canal to Teeth and Cortical Bone. J Endod. 2016;42(2):221–4.

11. Gu L, Zhu C, Chen K, Liu X, Tang Z. Anatomic study of the position of the mandibular canal and corresponding mandibular third molar on cone-beam computed tomography images. Surg Radiol Anat. 2018;40(6):609–14.

12. Lee B, Park Y, Ahn J, Chun J, Park S, Kim M, Jo Y, Ahn S, Kim B, Choi S. Assessment of the proximity between the mandibular third molar and inferior alveolar canal using preoperative 3D-

CT to prevent inferior alveolar nerve damage. Maxillofac Plast Reconstr Surg. 2015;37(1):30.

13. Schneider T, Filo K, Kruse AL, Locher M, Grätz KW, Lübbers HT. Variations in the anatomical positioning of impacted mandibular wisdom teeth and their practical implications. Swiss Dent J. 2014;124(5):520–38.

14. Kovisto T, Ahmad M, Bowles WR. Proximity of the mandibular canal to the tooth apex. J Endod. 2011;37(3):311–5.

15. Nair UP, Yazdi MH, Nayar GM, Parry H, Katkar RA, Nair MK. Configuration of the inferior alveolar canal as detected by cone beam computed tomography. Conserv Dent. 2013;16(6):518–21.

16. Yousuf W, Khan M, Mehdi H. Endodontic Procedural Errors: Frequency, Type of Error, and the Most Frequently Treated Tooth. Int J Dent. 2015;2015:673914.

17. Simonton JD, Azevedo B, Schindler WG, Hargreaves KM. Age- and gender-related differences in the position of the inferior alveolar nerve by using cone beam computed tomography. J Endod. 2009;35(7):944–9.

18. Ghaeminia H, Meijer GJ, Soehardi A, Borstlap WA, Mulder J, Bergé SJ. Position of the impacted third molar in relation to the mandibular canal. Diagnostic accuracy of cone beam computed tomography compared with panoramic radiography. Int J Oral Maxillofac Surg. 2009;38(9):964–71.

19. Xu GZ, Yang C, Fan XD, Yu CQ, Cai XY, Wang Y, He D. Anatomic relationship between impacted third mandibular molar and the mandibular canal as the risk factor of inferior alveolar nerve injury. Br J Oral Maxillofac Surg. 2013;51(8):e215–9.

20. Polycarpou N, Ng YL, Canavan D, Moles DR, Gulabivala K. Prevalence of persistent pain after endodontic treatment and factors affecting its occurrence in cases with complete radiographic healing. Int Endod J. 2005;38(3):169–78.